Neonatal Pictures

Dr. Kamal El Tohami
Professor of Pediatrics

Caput Succidenium

Caput Succidenium

Cephalohematoma

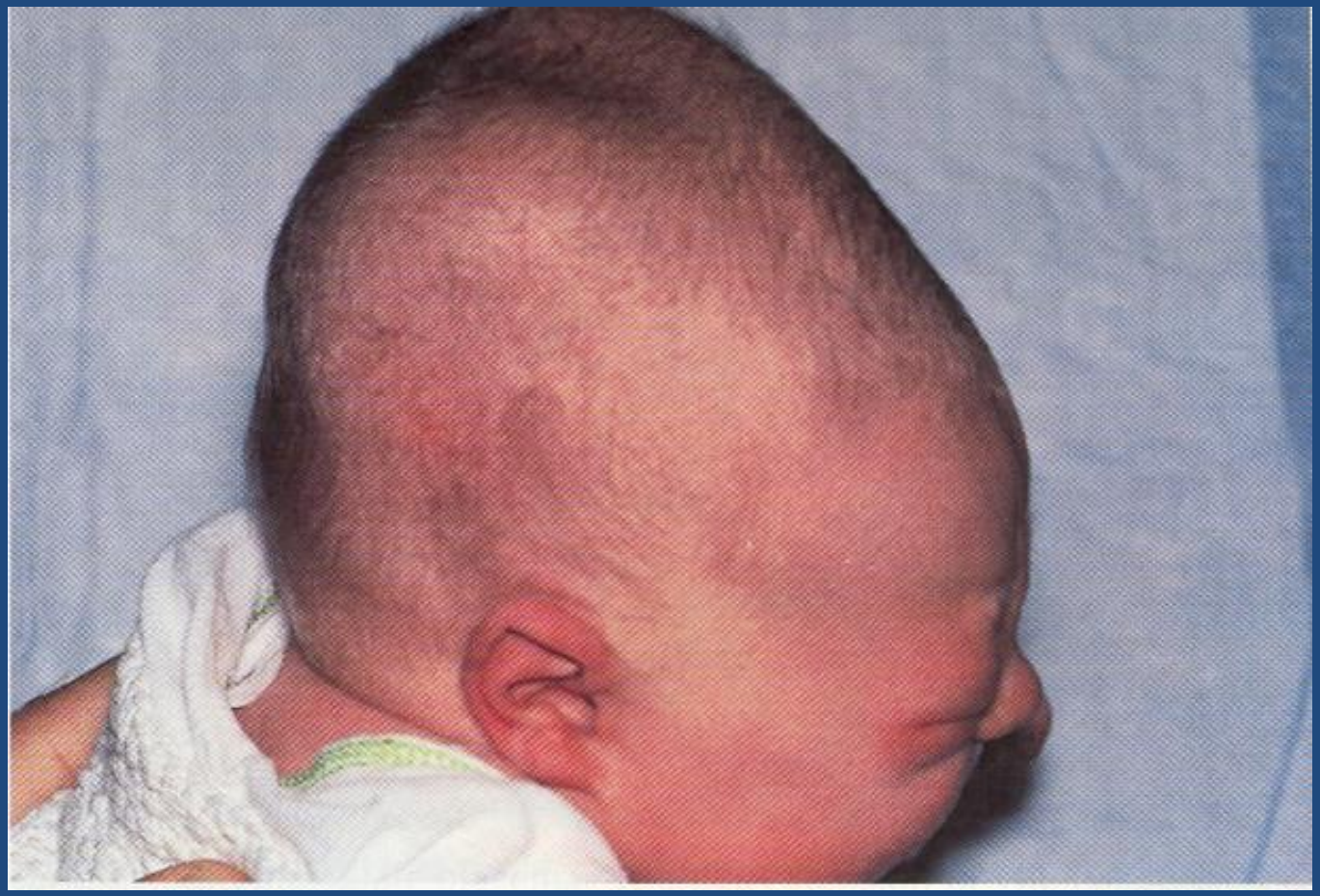

Cephalohematoma

Cephalohematoma

Congenital Glucoma

Umblical Cord Care

Cord Hematoma

Cyanosis

Pelothera

Jaundice

Mongolian Spots

Mongolian Spots

Skin mottling

Meconium Stained Baby

Ophthalmia Neonatorum

Facial Palsy

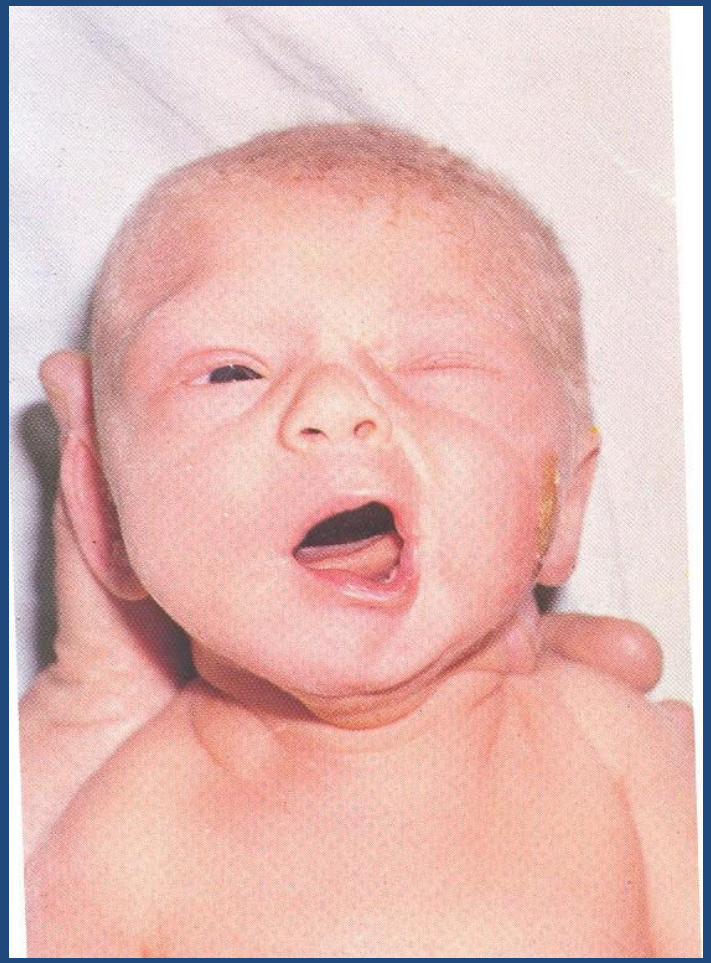

Tetanus Neonatorum

Tetanus Neonatorum

Full Term Baby

Abortion

Neonates

Full Term Baby

Preterm Baby

Preterm Baby

Intrauterine Growth Retardation
IUGR

IUGR

Post Term

Infant of Diabetic Mother

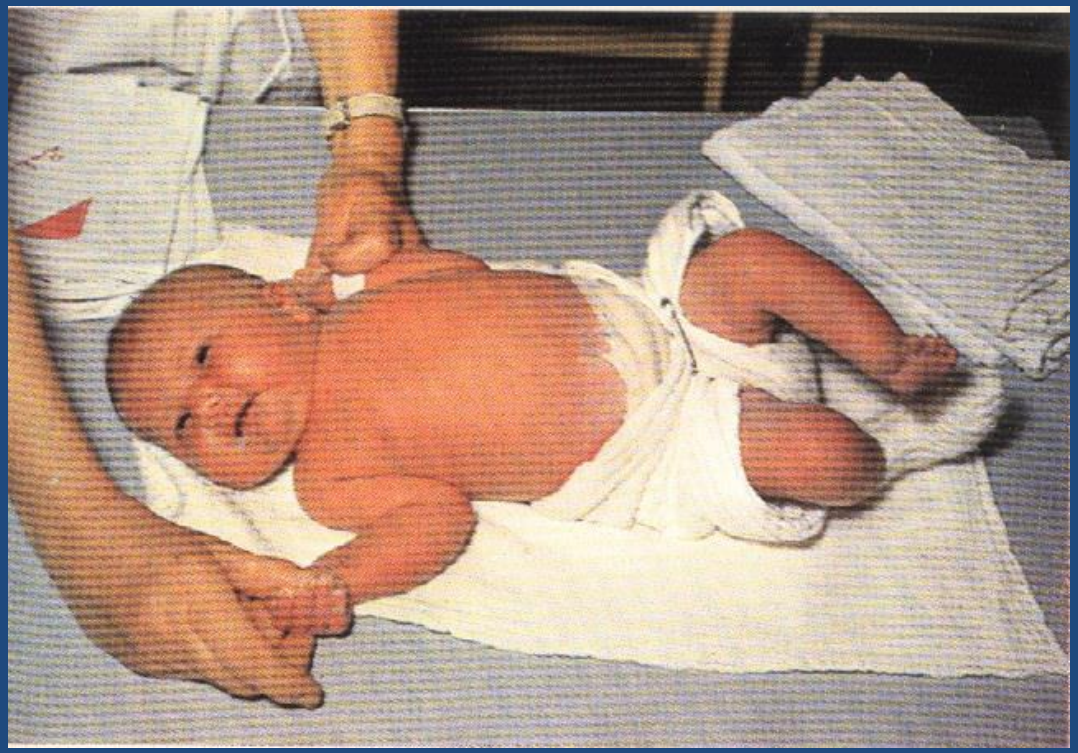

Large for Gestational Age

Neonates

Incubator

NICU Equipments

NICU Equipments

Ambo Bag

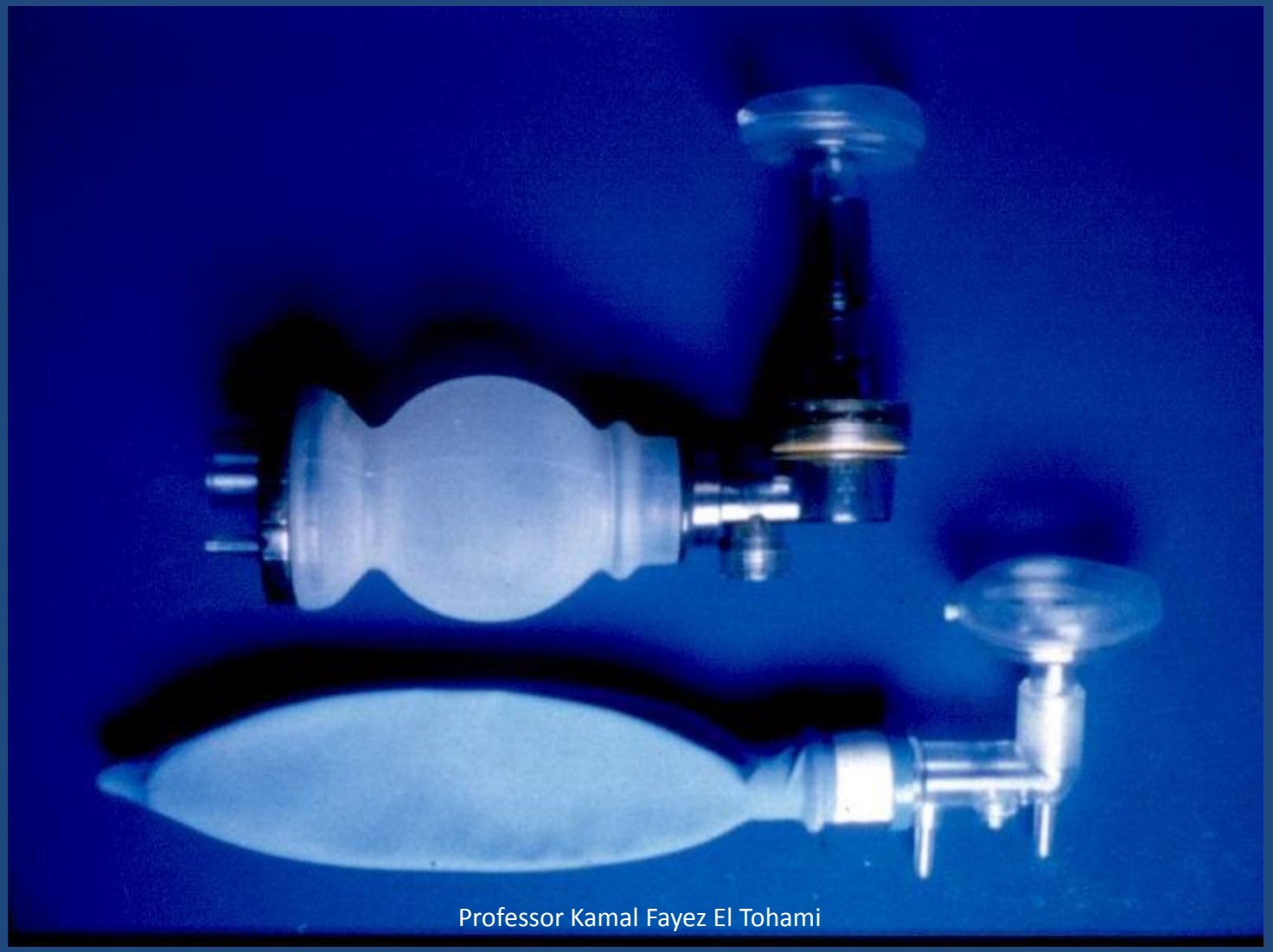

Head Box

Radiant Warmer

Radiant Warmer

Suction Tools

Suction

Moro Reflex

Moro Reflex

Stepping Reflex

Stepping

Rooting Reflex

Sucking Reflex

Thanks

Dr. Kamal El Tohami
Professor of Pediatrics